



Rotary Club of Shanghai
Club # 60725 (District # 52)

First Chartered 1 October 1919
Re-chartered 27 March 1946
Provisional Status 16 June 2001
Re-chartered 8 February 2006

Club Address

Building 6, Lane 1279 Zhongshan
West Road, Shanghai 200051,
China

Officers 2007 - 2008

PRESIDENT
Roger Owens
VICE PRESIDENT
Andrew Hill
PRESIDENT-ELECT
Tom Thong
SECRETARY
Dr. Kim-Fee Cheah
TREASURER
Elmar Weitzel

Directors

CC Wu
Randal Eastman
Terry Chu
Pradeep Kumar
Frank Yih
Wingsee AuYeung

Weekly Meetings
Tuesday 18:30
Regal International East Asia Hotel
516 Hengshan Road
Shanghai 200030 PRC

www.rotaryshanghai.org

April 19, 2008

Certificate of Appreciation to Gift of Life Shanghai Donors

Dear Fellow Rotarians of Hasselt-Herckenrode:

We would like to thank you for your generous support, which has provided a second chance of life to ***Gou Yong-Xiang***.

Witnessing ***Gou Yong-Xiang's*** improved health condition shortly after the life saving open heart surgery is such a dynamic and wonderful feeling, and we would like to share with you in the attached report, which provides a summary of the case.

On behalf of ***Gou Yong-Xiang***, the family, the hospital staffs, and the Rotary Club of Shanghai, we would sincerely express our gratitude for your gracious deeds.

Please feel free to contact me if there you have any question in this regard.

Yours in Rotary,



Wingsee AuYeung
Chairman, Gift of Life Shanghai
wingsee@pkfchina.com

Cc: Board of Directors - Rotary Club of Shanghai
Elmar Weitzel – Treasurer, Shanghai Gift of Life Committee

“Gift of Life” Candidate 2007#23

Filename: GOL2007#23MR.doc

April 21, 2008



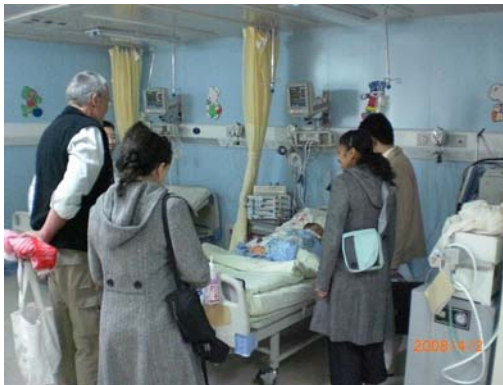

Gou Yong-Xiang(勾用翔), 2 years old boy, born in October 29, 2005.

Address: No. 2 Group, GouYing Village, HuangZhai Township, ShangShui County, Henan Province. Tel: (0394) 589-4166.

His family is very poor.

Diagnosis: Atrial Septal Defect.

Date of operation was on April 1, 2008.

Operation: Operation was undertaken under cardiopulmonary bypass April 1, 2008. An ASD was found of 2cm in diameter was repaired. Operation was smooth.

He was discharged in excellent condition from Shanghai Chest Hospital on April 15, 2008.